

()

/ /
/ /

;

(OKC)

*

(OKC)

•

•

OKC .

OKC

1

—

OKC

•

•

OKC

$$(\quad)$$

OKC

OKC

•

•

OKC

•

•

(IHC)

•

•

OKC

(OKC)

OKC

.()

.()

Hormia

OKC

. ()

OKC

OKC

Incisional

. ()

Morgan

. ()

OKC

OKC

OKC

OKC

Mathew

OKC

OKC

OKC

GAO . ()

. ()

OKC

OKC

OKC

. ()

. ()

OKC

. ()

-

Meredith

Fine Needle Aspiration Biopsy

(FNAB)

OKC

OKC

OKC

OKC

. ()

()

(Xylene)

(

(

 $(+++)$

)

(

human cytokeratin)

.()

(%) OKC

(%)

.(P < /)

(%)

(%)

(%) OKC

.(P < /)

% OKC %
% OKC %

(% /)	(% /)	(N=19)
(% /)	(% /)	(N=12)
(% /)	(% /)	(N=16)
(% /)	(% /)	(N=47)

Mann – Whitney

OKC





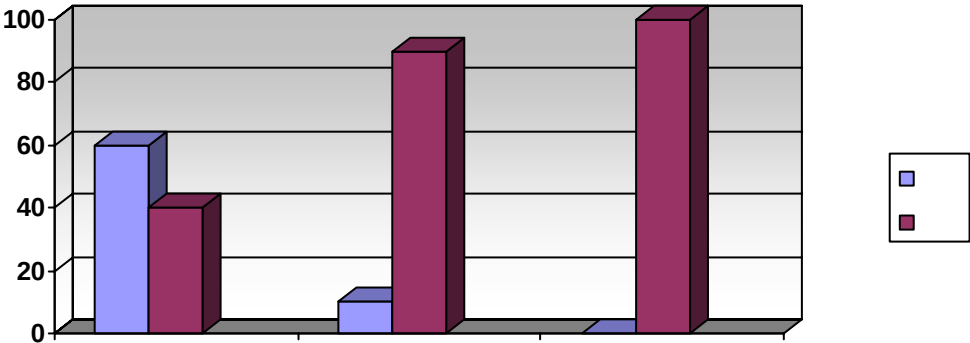

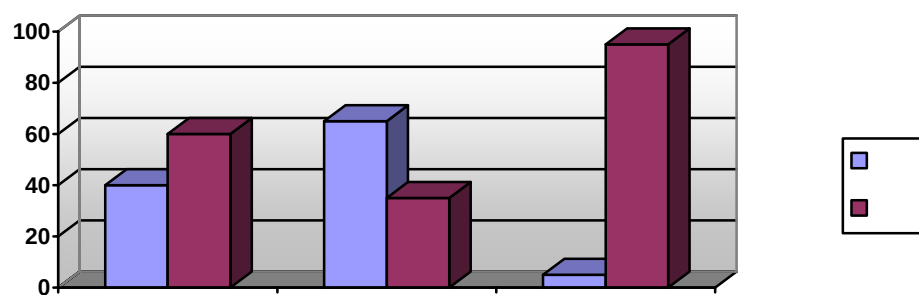

-

.()

OKC

.()

.()

.()

OKC

Morgan

OKC

OKC

%

OKC %

()

%

OKC %

Mathew

OKC

OKC

()

OKC

-

OKC

REFERENCES

1. Neville D, Allen B. Oral and Maxillofacial Pathology . 2nd Ed. Wb Saunders 2002.
3. Mervyne S. The aggressive nature of the odontogenic keratocyst: is it a benign cystic neoplasm? Part 1: Clinical and early experimental evidence of aggressive behaviour. J Oral Oncol 2002;38:219-26.
4. Meredith A, William CF, Maria T, Leonard BK. Differentiation of odontogenic keratocyst from non keratinizing cysts by use of FNA (Fine-Nedle Aspiration) Biopsy and cytokeratin 10 staining . J Oral Maxillofacial Surg 2000;58:935-40.
5. Ben Z. Hean and Neck surgical pathology. Williams and Wikins and wikins 2000. pp:204-20.
6. Mervyn S. The aggressive nature of the odontogenic keratosyst : is it a benign cystic neoplasm ? part 2 : proliferation and genetic studies. J Oral Oncol 2002;38:407-15.
7. John GM, Ben ZP, Samir SS, Michael J. Cytokeratin expression in the odontogenic keratocyst. J Oral Maxillofac Surg 2000;58:862-5.
8. Home M. Epression of cytokeratin in odontogenic jaw cysts: Monoclonal antibodies reveal distinct variation between the different cyst types. J Oral Pathology 1987;16:338-46.
9. Morgan PR, Shirlow PJ, Johnson NW. Potential application of antikeratin antibodies in oral diagnosis . J Oral Pathol 1987;16:212-22.
10. Gao Z, Mackenzie IC. Cytokeratin expression of the odontogenic epithelia in dental follicles and developmental cysts. J Oral Med 1989;18(2):63-7.
11. McDonald AW, Fletcher A. Expression of cytokeratin in the epithelium of dentigerous cysts and odontogenic keratocysts. And aid to diagnosis . J Clin Pathol 1989;42:736-9
12. Mervyn S: The aggressive nature of the odontogenic keratosyst : is it a benign cystic neoplasm? Part 3: Immunocytochemistry of cytokeratin and other epithelial cell markers. J Oral Oncol 2002;(38):407-15.

-
13. Morgan PR, Shirlow PJ, Jhonson NM, Lerigh IA, Lane EB. Potential applications of antikeratin antibodies in oral diagnosis. *J Oral Pathol* 1987;16:212-22.
 14. Mathews JB, Moson GI, Browne RM. Epithelial cell markers and proliferating cells in odontogenic jaw cysts. *J Pathol* 1988;156:283-90.